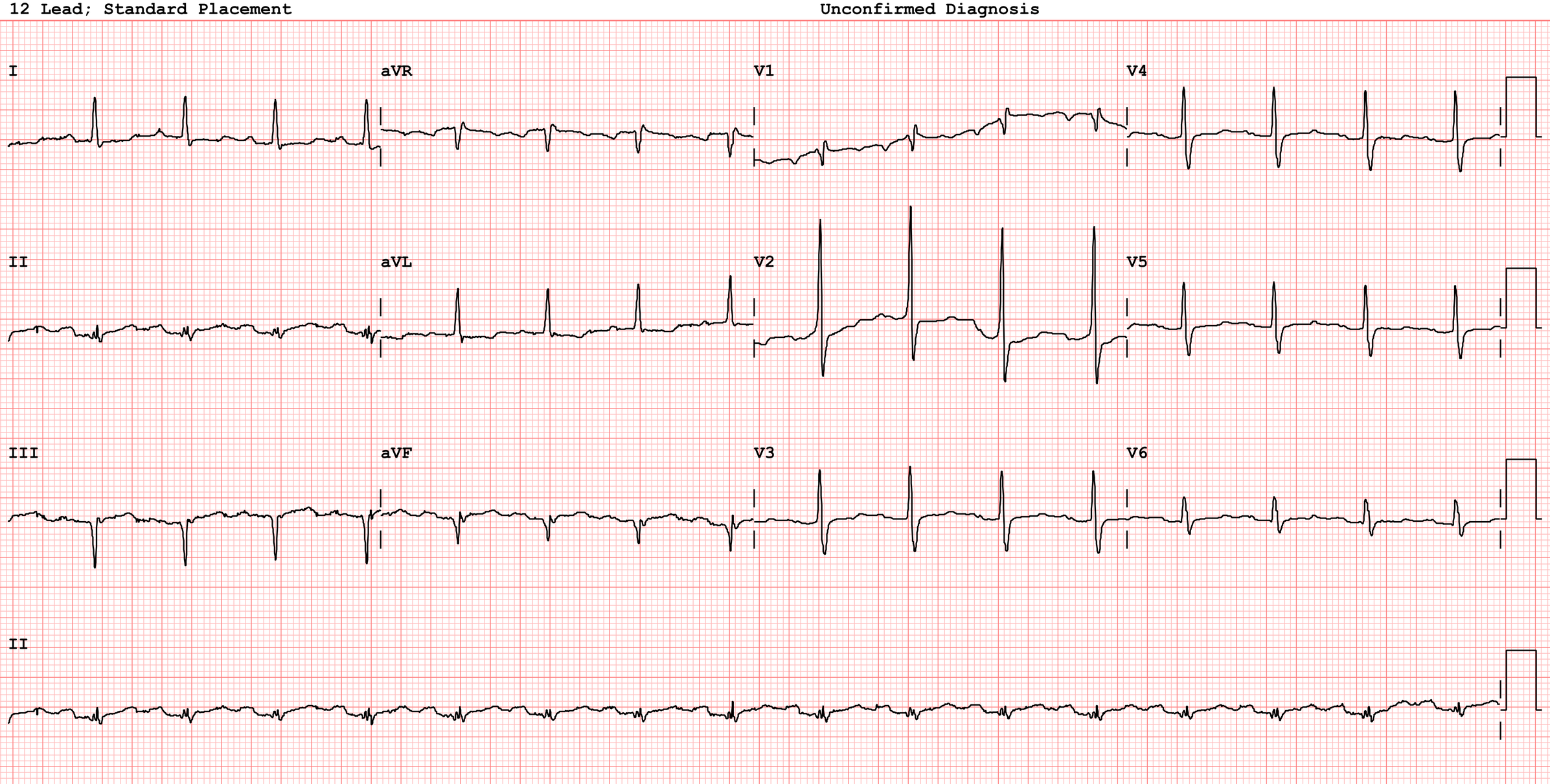
CHANDRAMOULI 31/01/2024 13:37:42

89 Years Male SRINIVASA HEART CENTRE,HNK,WGL.

Rate	98	. SINUS RHYTHM	normal P axis, V-rate 50- 99
RR	612	. PROBABLE LEFT ATRIAL ENLARGEMENT	P >50mS, <-0.10mV V1
PR	192	. INCOMPLETE RIGHT BUNDLE BRANCH BLOCK	QRSd >112, terminal axis(90,270)
QRSD	112	. PROBABLE INFERIOR INFARCT, RECENT	Q>25mS, ST>0.07mV, T neg, II-aVF
QT	316	. LATERAL LEADS ARE ALSO INVOLVED	lat Q or ST-T abnormalities
QTcB	404	. BASELINE WANDER IN LEAD(S) V1	
QTcF	372		
--AXIS--			
P	42		
QRS	-31		
T	115		

- ABNORMAL ECG -

12 Lead; Standard Placement Unconfirmed Diagnosis



Device: Speed: 25 mm/sec Limb: 10 mm/mV Chest: 10.0 mm/mV F 60~ 0.15-150 Hz 100B CL P?